

**CASE 2: FIG. 2**

Seventeen-year-old male, **twisting basketball injury**. **Fracture fragment measures 1 cm on radiographs**. **Surgical size of fragment 2 cm**. At surgery associated minor injury to the medial edge of the patella was present.



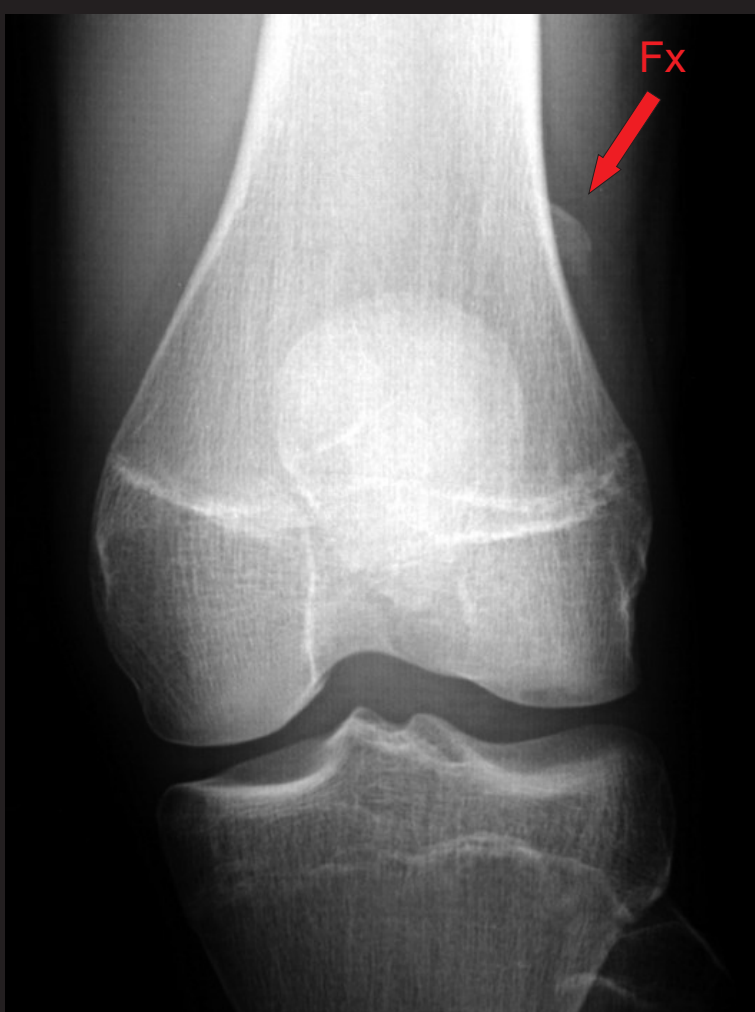

**A**



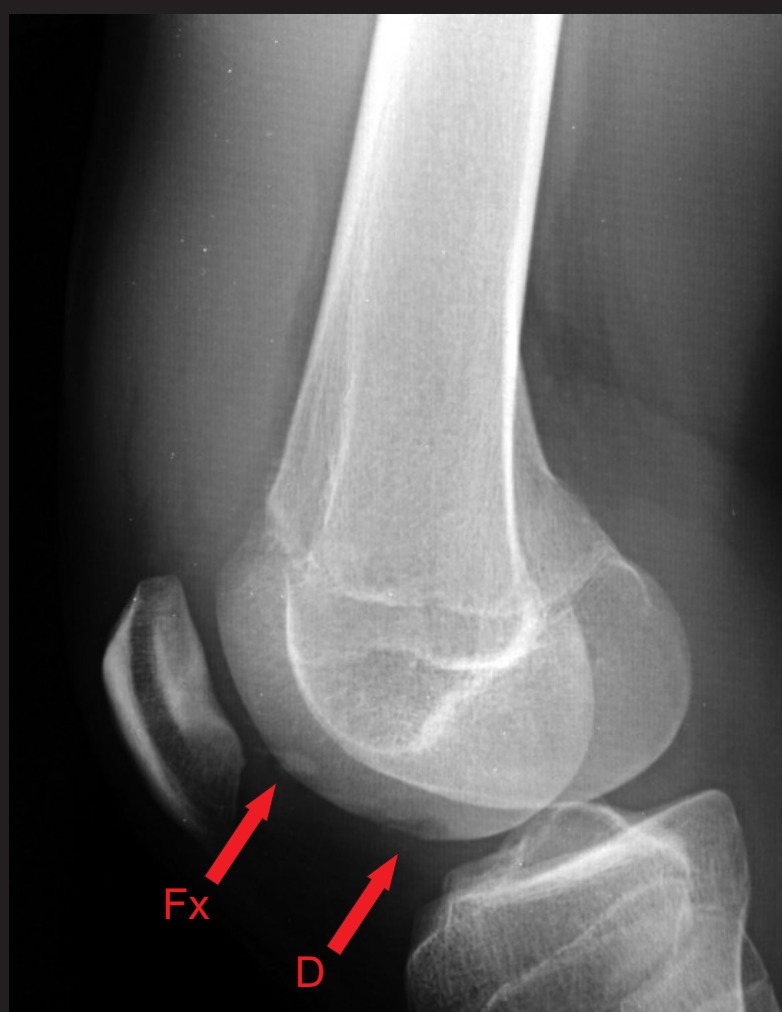

**B**

**Fig. 2. A.** AP view demonstrates the **avulsed bony fragment (Fx) in the suprapatellar bursa**. **B.** Lateral view demonstrates that **the fracture fragment (Fx) has moved**. **In addition a lucent defect is seen in the lateral femoral condyle indicating the donor (D) site**. A suprapatellar joint effusion is present.